



CARDIORISK AAA SCREENING

Patient Name: LANGHAM, ANNETTE Date: 12-08-2023

DOB: 12/14/1956 Sex: F

Referring Provider: NISHANT MAGAR

Vascular Technician: MICHELE WALTERS

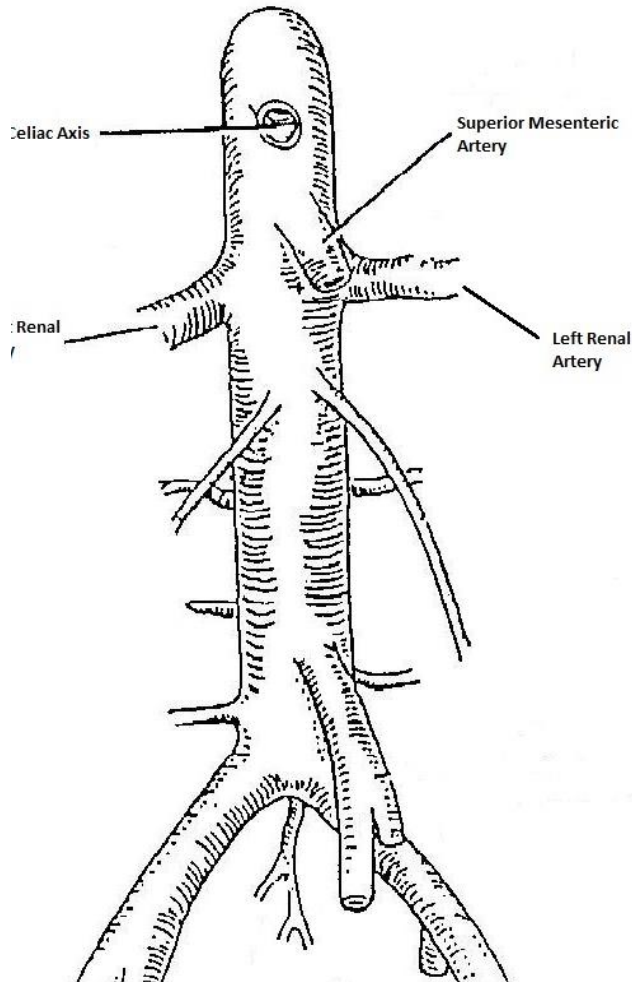

Aorta Prox

2.1 cm Trans X 2.1 cm AP

Aorta Mid

1.8 cm Trans X 1.8 cm AP

Aorta Distal

1.7 cm Trans X 1.7 cm AP

Comments: No Abdominal Aortic Dilatation / Aneurysm was identified in the submitted images. There was no plaque identified in the submitted images.



